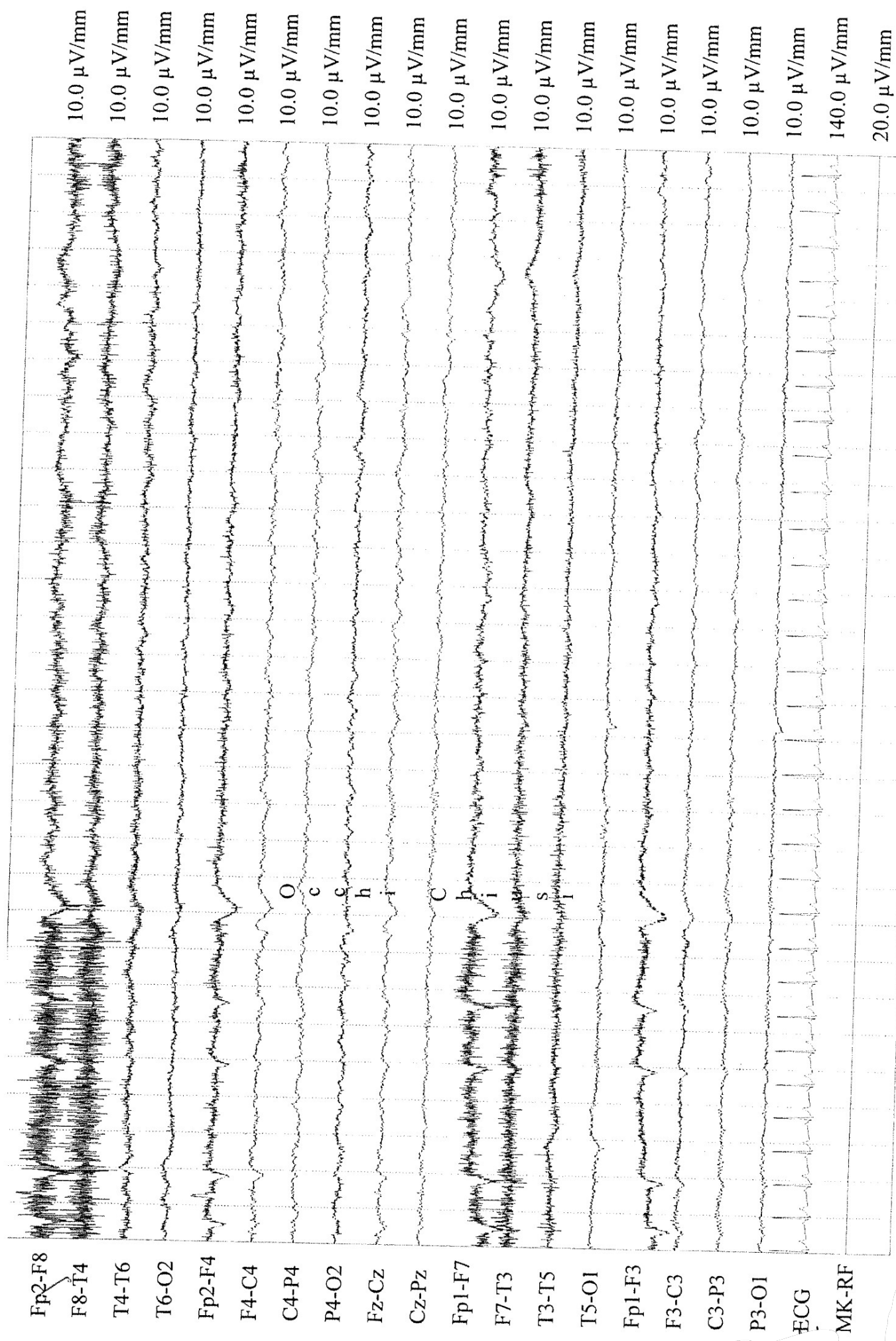








10.0 µV/mm

10.0 µV/mm

10.0 µV/mm

10.0 µV/mm

10.0 µV/mm

10.0 µV/mm

10.0 µV/mm

10.0 µV/mm

10.0 µV/mm

10.0 µV/mm

10.0 µV/mm

10.0 µV/mm

10.0 µV/mm

10.0 µV/mm

10.0 µV/mm

10.0 µV/mm

10.0 µV/mm

10.0 µV/mm

10.0 µV/mm

10.0 µV/mm

10.0 µV/mm

10.0 µV/mm

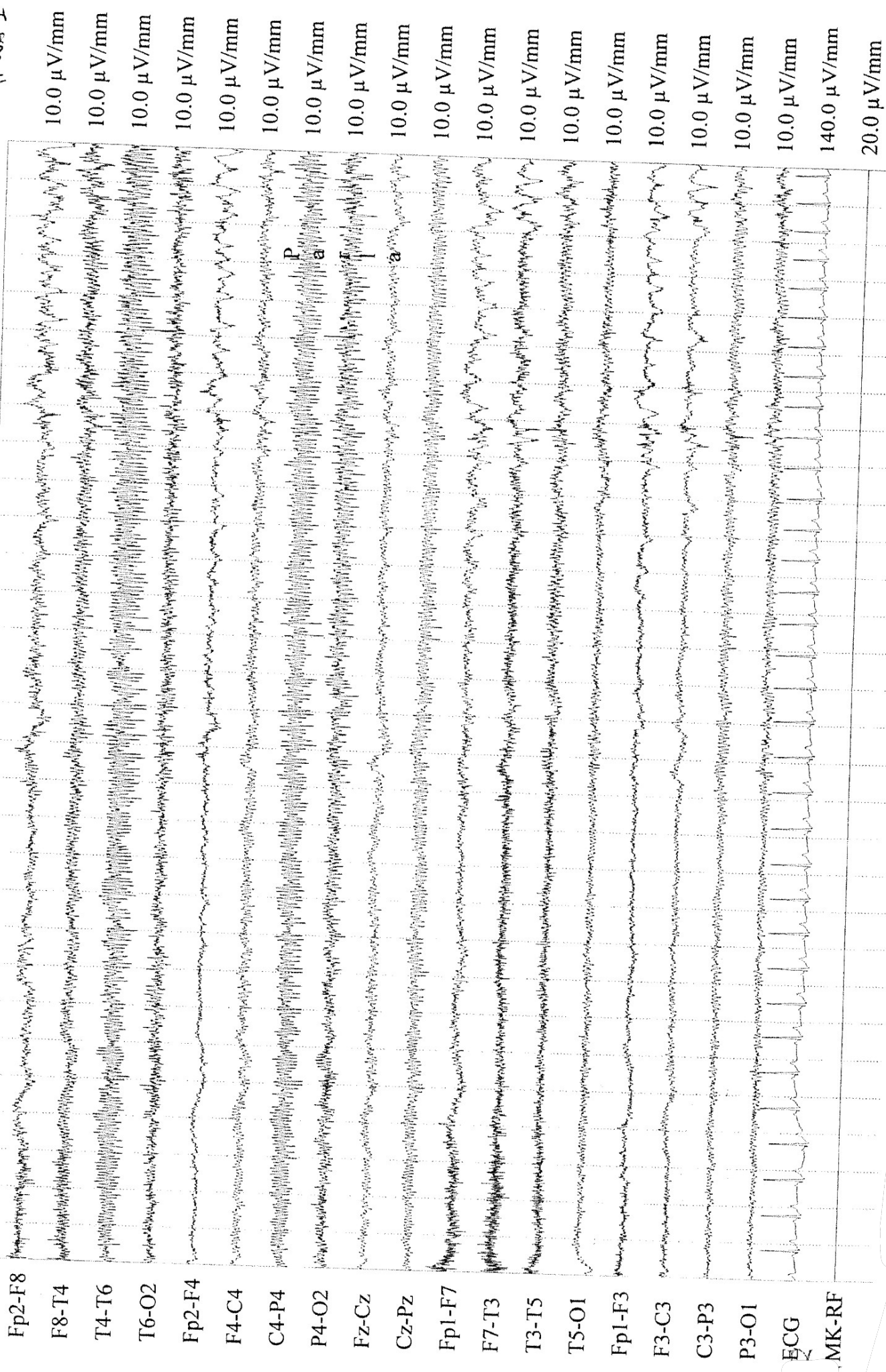

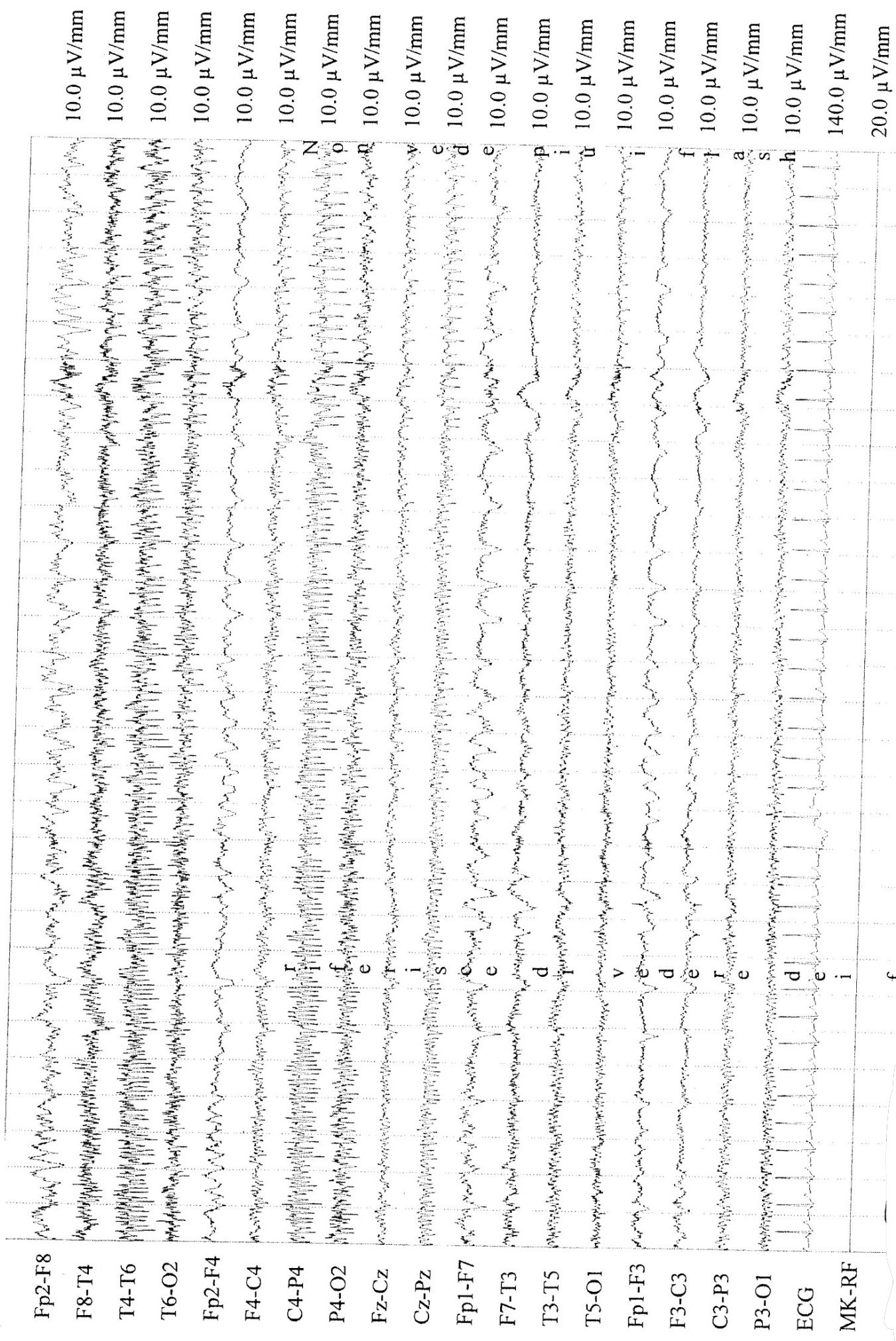

Handwritten signature/initials.

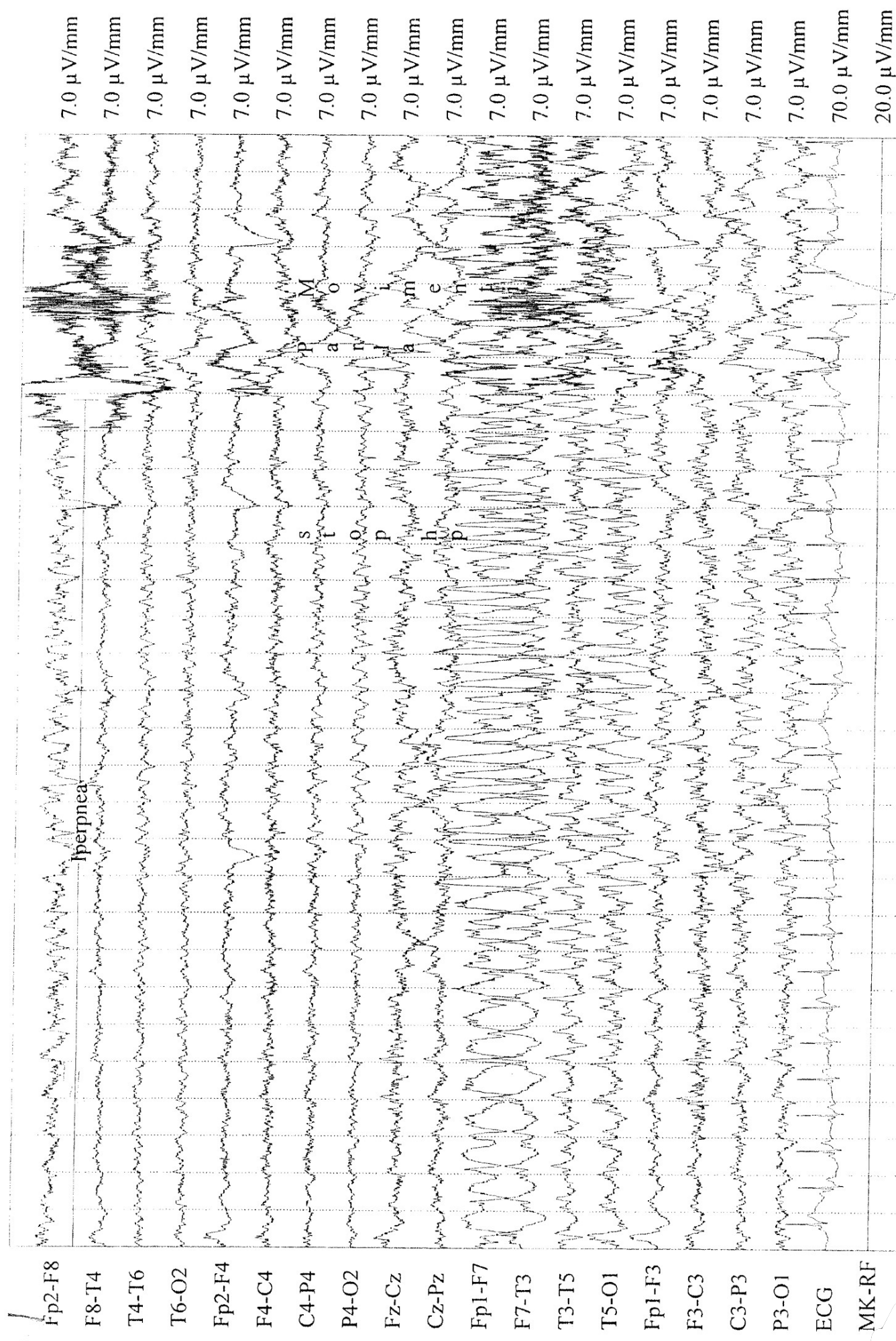

10:52:30
[00:09:29]

Montage: DX - C - SIN - TC: 0.30 s - HF: Aperto Notch: Y

10:53:00
[00:10:08]



10:45:26

[00:02:34]

05/06/1942

10:45:56

[00:03:04]

Montage: DX - C - SIN - TC: 0.30 s - HF: Aperto Notch: Y

1

mm 2 C



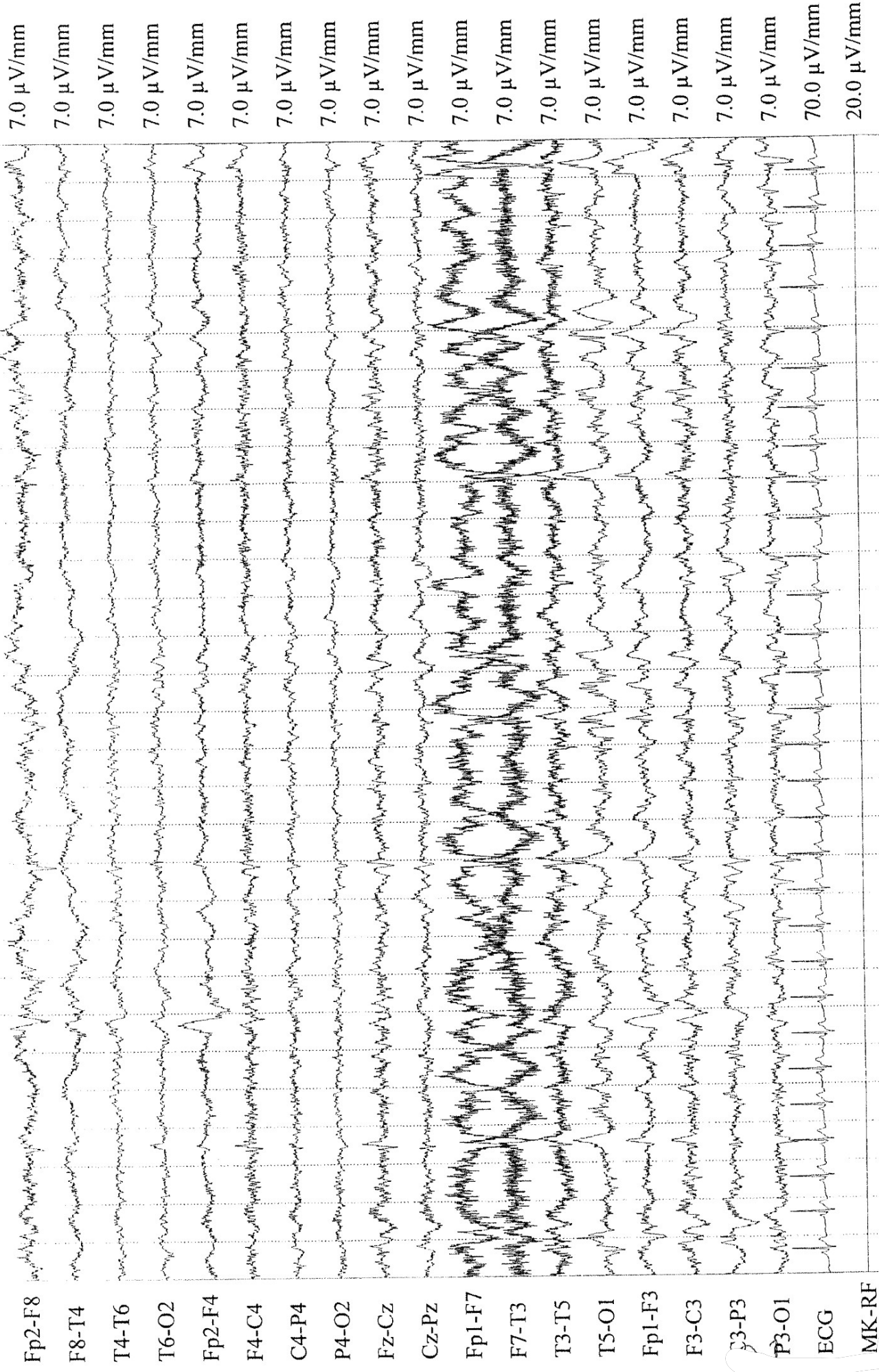

10:44:22
[00:01:30]

05/06/1942
Montage: DX - C - SIN - TC: 0.30 s - HF: Aperto Notch: Y

10:44:52
[00:02:00]



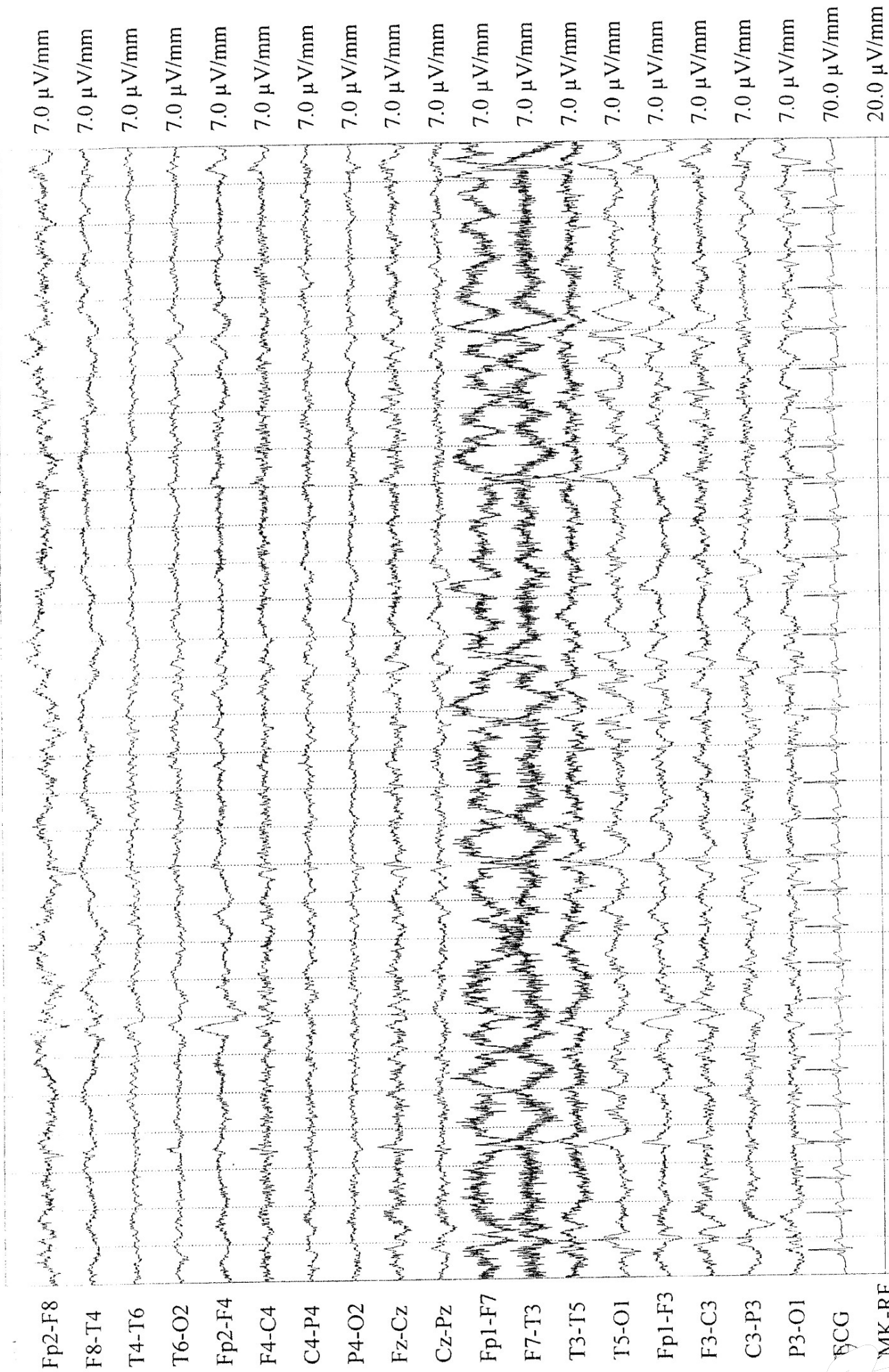

10:44:22
[00:01:30]

10:44:52
[00:02:00]
Montage: DX - C - SIN - TC: 0.30 s - HF: Aperto Notch: Y

PAZIENTE MASCHIO DI 75 ANNI

Esame ENGrafico di controllo eseguito come da protocollo per sospetta neuropatia ai 4 arti
 altezza 168 cm circa

VCM	Siti/Segmenti	Latenza ms	Ampiezza mV	Durata ms	Area mVms	Distanza mm	Velocità m/s
Medianus Dx	ABP-Polso	10,7	3,4	21,8	14,5	80	
	Polso-Gomito	19,1	3,3	14,8	18,3	200	23,8
Ulnaris Dx	Adm-Polso	6,2	6,0	20,6	25,5	80	
	Polso-SottoGomito	13,9	4,3	17,3	19,2	190	24,7
	SottoGomito-SopraGomito	17,0	3,8	16,0	16,3	90	29,0
Medianus Sx	ABP-Polso	8,9	7,2	20,7	31,7	80	
	Polso-Gomito	18,6	4,7	14,7	19,8	230	23,7
Ulnaris Sx	Adm-Polso	6,8	4,1	27,2	15,3	80	
	Polso-SottoGomito	14,5	3,4	17,0	12,2	190	24,7
	SottoGomito-SopraGomito	17,8	3,1	15,7	13,8	90	27,3
Peroneus Dx	Pedideo-Caviglia	16,0	0,174	21,0	1,5	80	
	Caviglia-Sottocaput	32,4	0,272	24,4	1,1	280	17,1
	Sottocaput-Sopracaput	37,6	0,156	20,6	0,794	110	21,2
Peroneus tib.ant. Dx	Tibiale Ant-Sottocaput	8,0	4,4	28,6	24,7	90	
	Sottocaput-Sopracaput	12,8	4,4	29,0	25,7	110	22,9
Tibialis Dx	Ab I dito-Malleolo Med	18,0	0,138	25,2	1,6	80	
	Malleolo Med-Cavo	43,0	0,193	28,8	2,6	310	12,4
Tibial gem.med Dx	gem med-cavo	8,6	5,7	29,4	28,1	150	
Tibial gem.med Sx	gem med-cavo	10,6	2,6	22,0	13,8	160	
Tibialis Sx	Ab I dito-Malleolo Med	9,8	0,123	37,0	6,1	80	
	Malleolo Med-Cavo	n.e.				380	
Peroneus Sx	Pedideo-Caviglia	11,4	0,694	19,6	2,9	80	
	Caviglia-Sottocaput	29,2	1,1	27,6	4,6	300	16,9
	Sottocaput-Sopracaput	33,6	1,1	25,4	4,5	90	20,5

VCS	Siti/Segmenti	Latenza ms	Ampiezza uV	Durata ms	Area uVms	Distanza mm	Velocità m/s
Medianus Dx	Polso-II Dito	n.e.				140	
Ulnaris Dx	Polso-V Dito					140	
Radialis Dx	dorso-tab anatomica	2,7	0,34	3,0	16,8	90	33,6
Radialis Sx	dorso-tab anatomica	3,2	1,18	2,4	24,6	100	30,9
Medianus Sx	Polso-II Dito	n.e.				140	
Ulnaris Sx	V Dito?-V Dito	3,6	0,85	2,2	2,08	140	39,3
	-V Dito?-V Dito	3,4	1,20	2,7	8,52	140	41,7
Peroneus suerfic Sx	FacciaLatGamba-Dorso Plede	n.e.				120	
Peroneus suerfic Dx	*****-Dorso Plede					120	



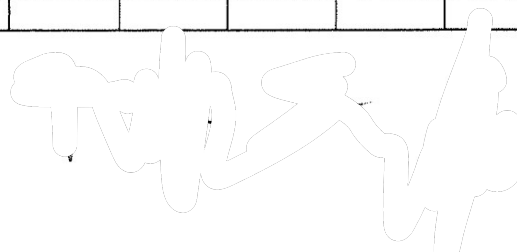

VCS	Siti/Segmenti	Latenza ms	Amplezza uV	Durata ms	Area uVms	Distanza mm	Velocità m/s
Suralls Dx	Malleolo Lat-	n.e.				120	
Suralls Sx	Malleolo Lat-Gamba	n.e.				120	

Onda F	Latenza M ms	Latenza F-M ms	Latenza F min ms	Latenza F max ms	Amplezza F/M	F %
Medianus Dx	8,8	n.e.	n.e.	n.e.	n.e.	n.e.
Ulnaris Dx	4,8	52,4	57,2	60,2	0,01	92
Medianus Sx	8,8	53,8	62,6	64,0	0,06	18
Ulnaris Sx	5,4	52,4	57,8	61,6	0,02	100

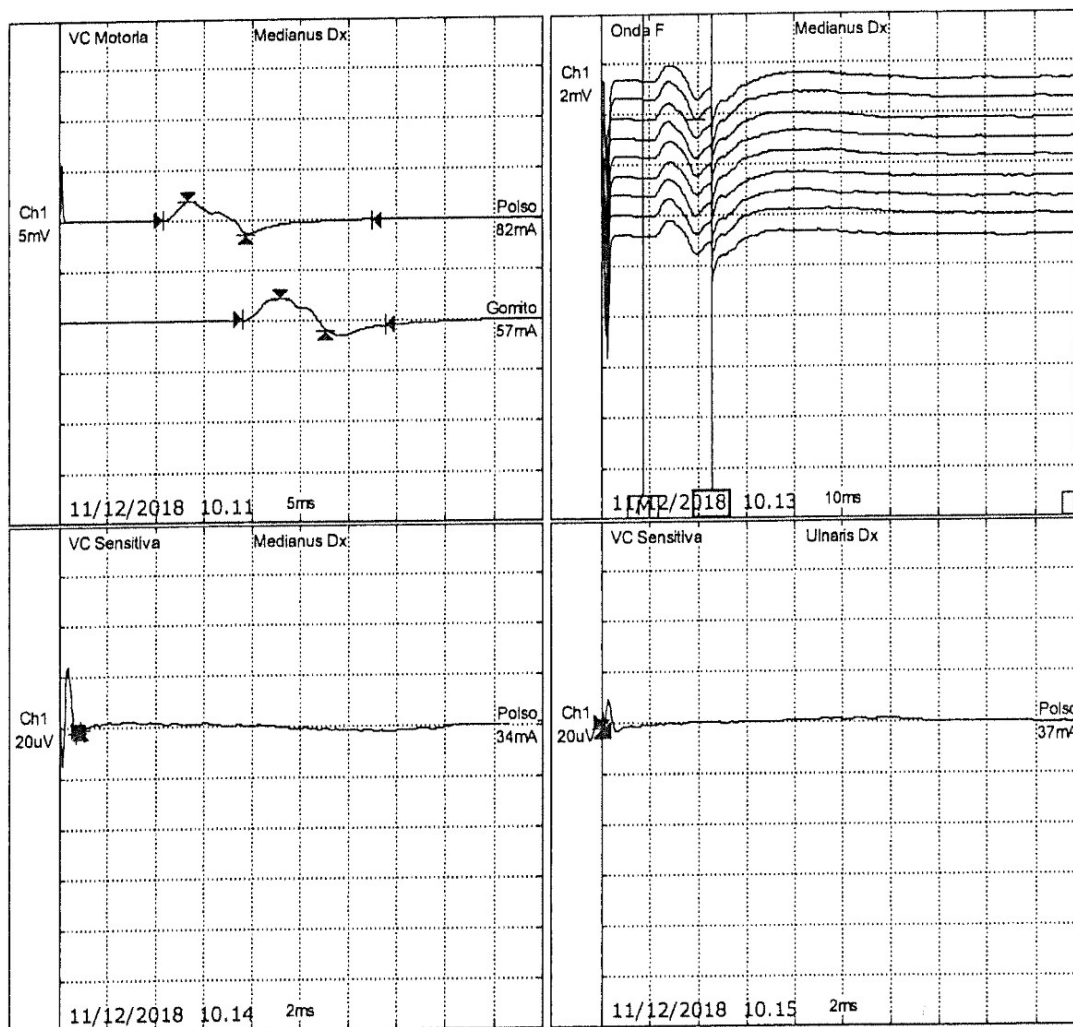

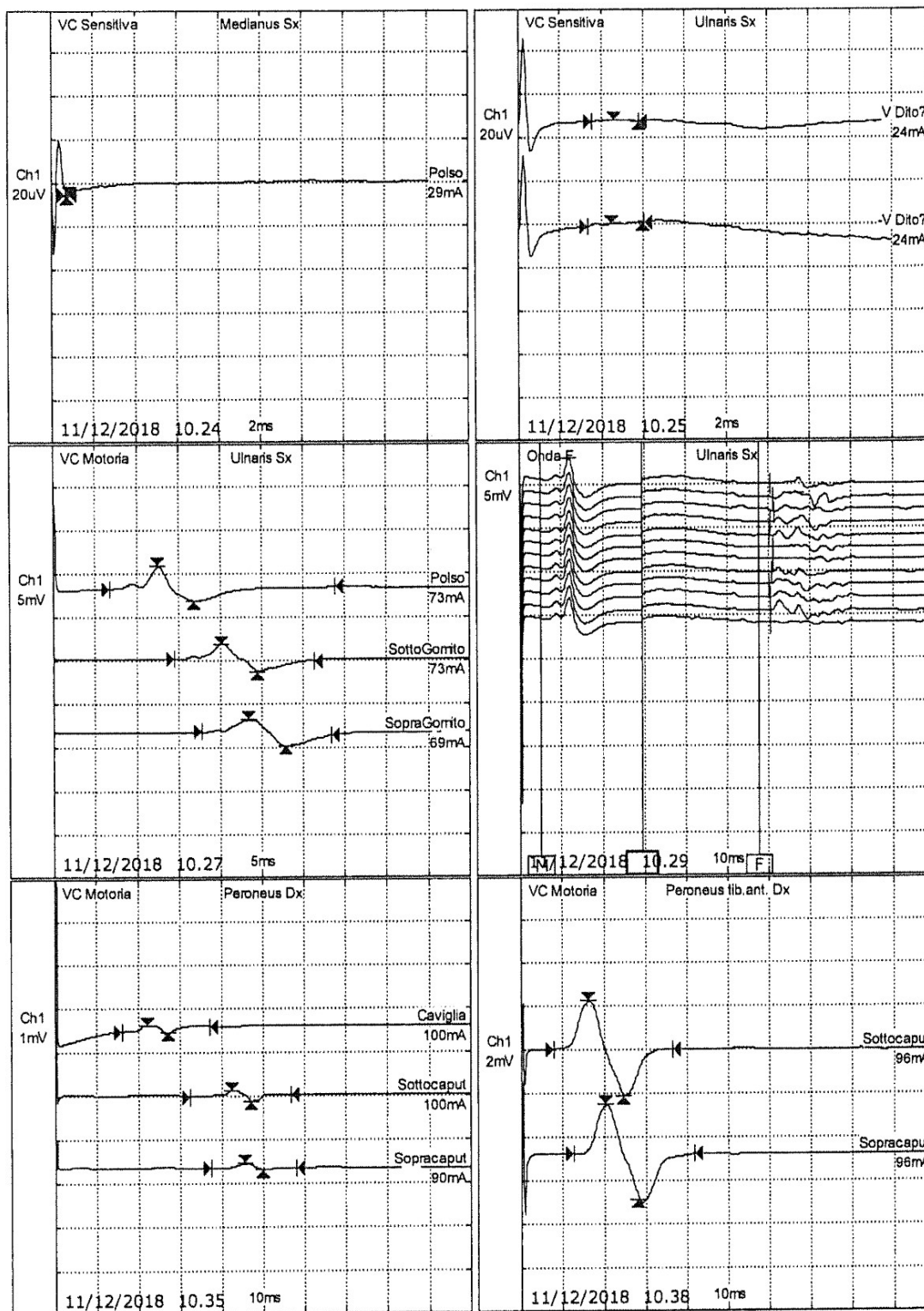

[Handwritten signature]



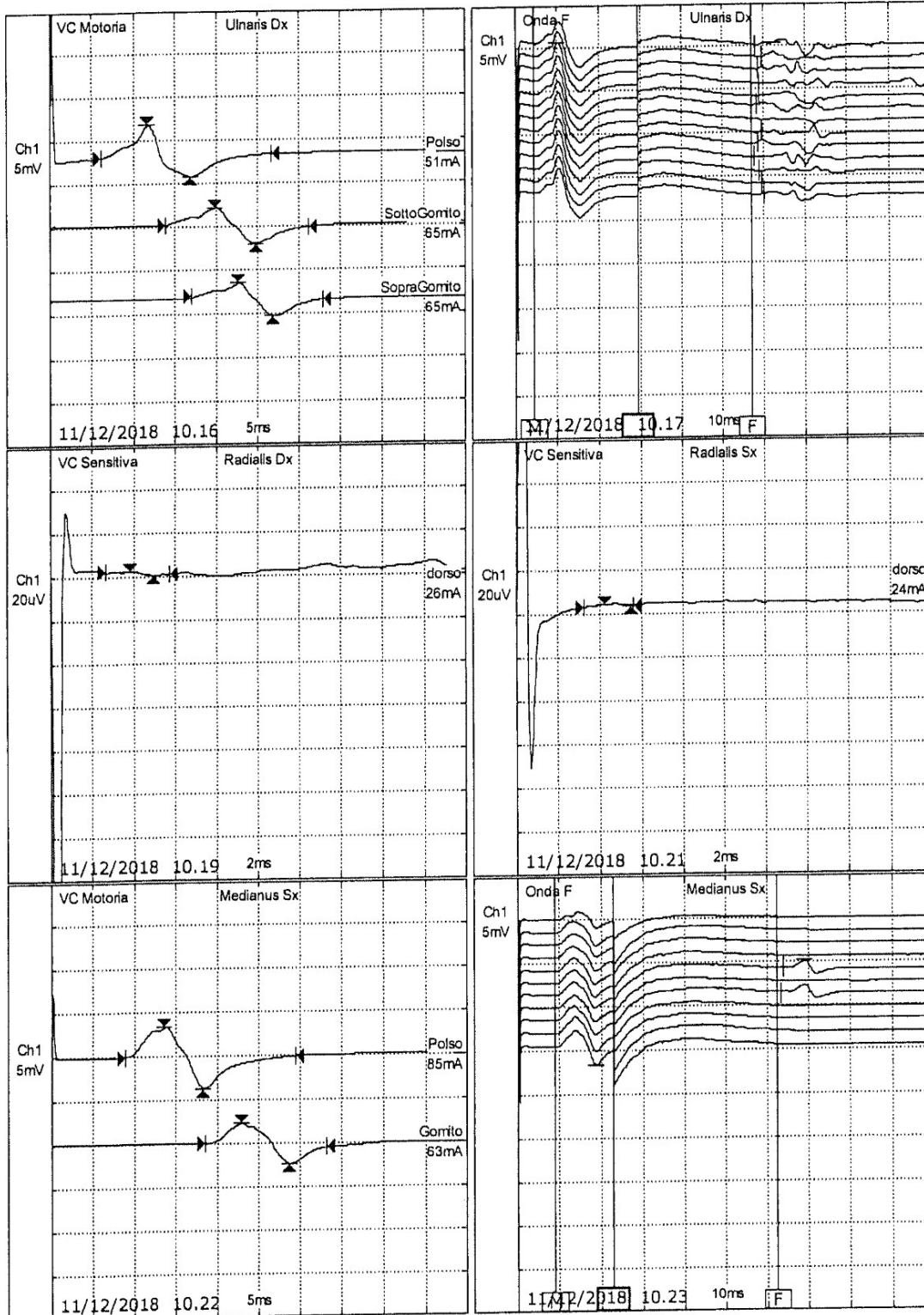

[Handwritten signature]





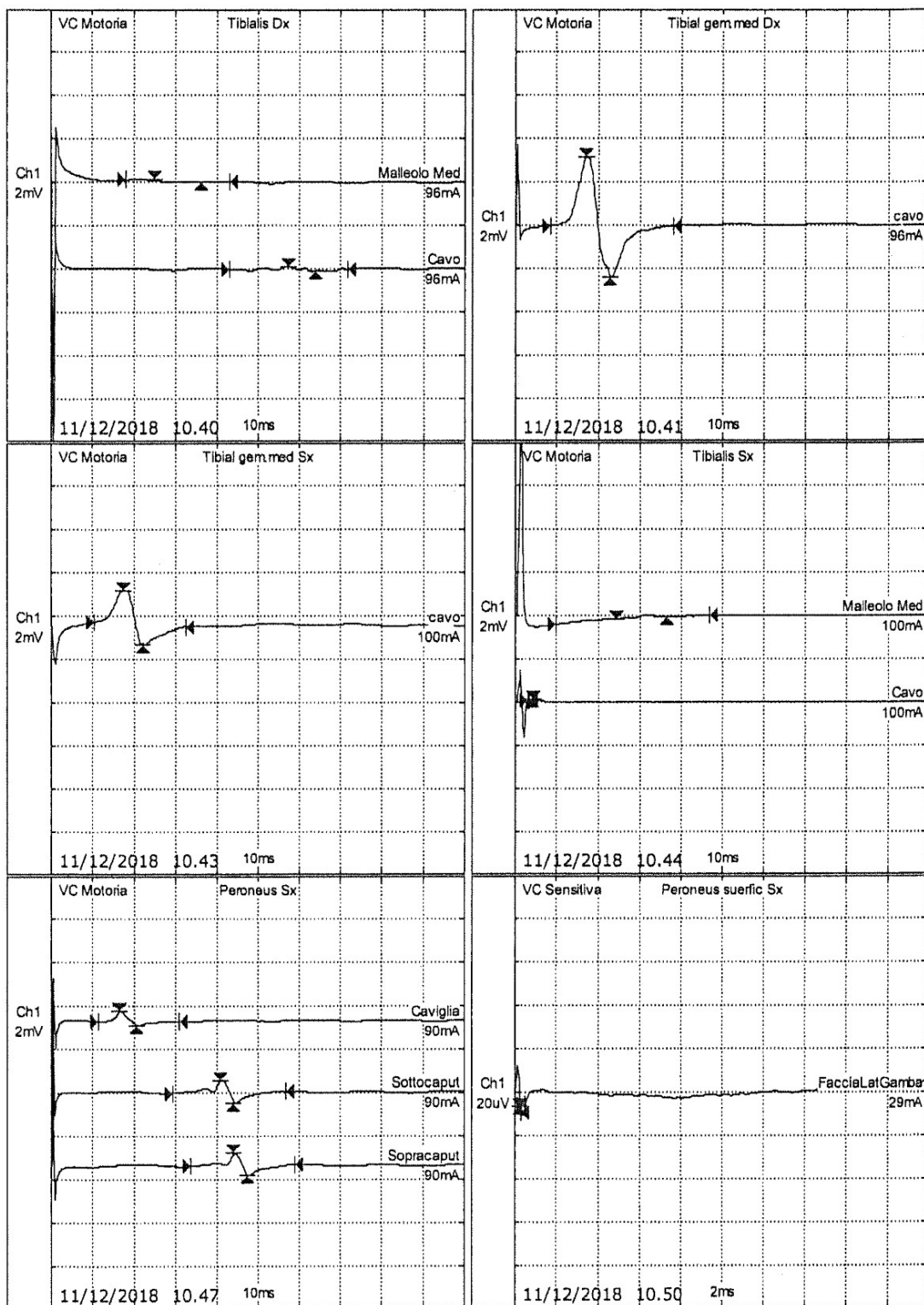

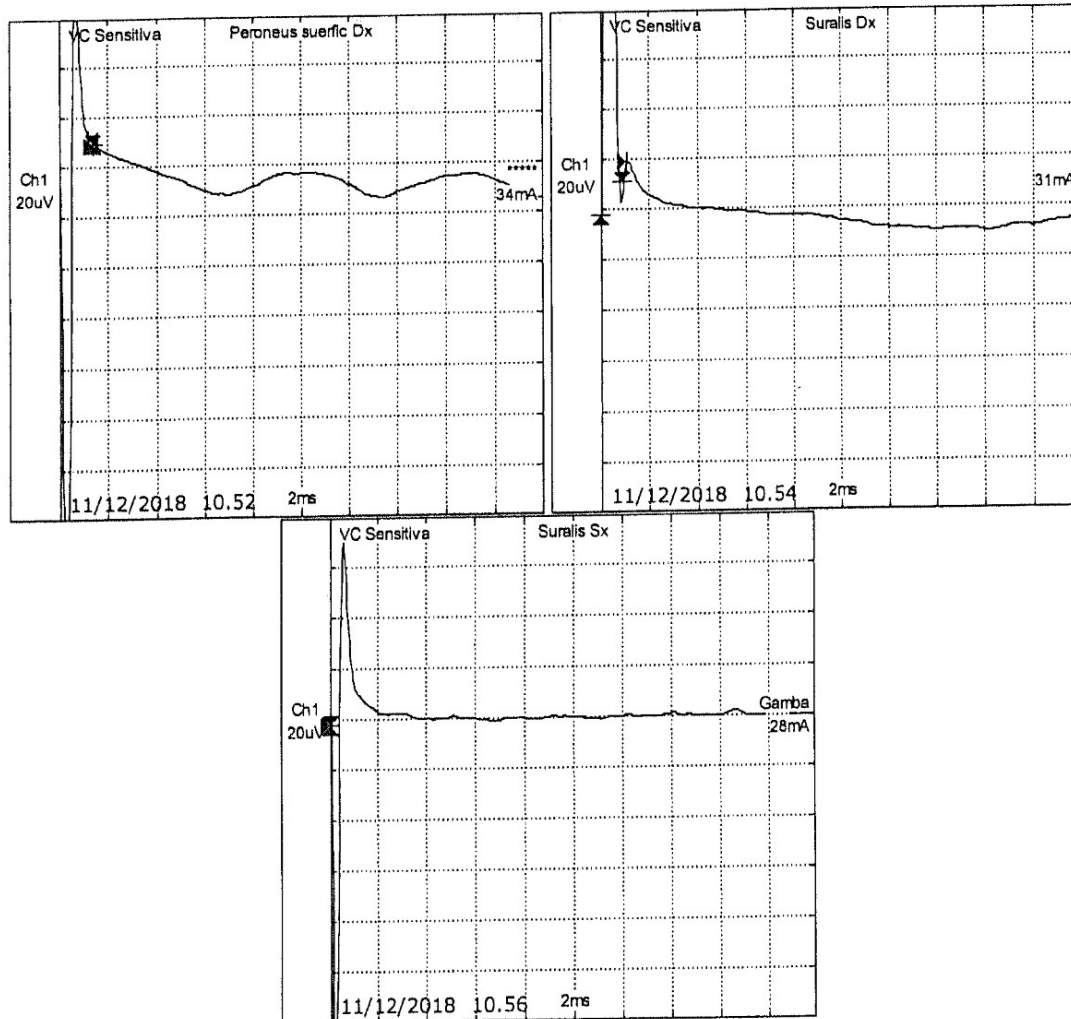

[Handwritten signature]